



**MARIA ISABEL ALVARADO CABRERO**

**Datos Generales**

**Nombre:** MARIA ISABEL ALVARADO CABRERO

**Máximo nivel de estudios:** DOCTORADO

**Antigüedad académica en la UNAM:** 29 años

---

**Nombramientos**

**Último:** PROFESOR ASIGNATURA A TP No Definitivo  
Facultad de Medicina  
Desde 01-01-2008 (fecha inicial de registros en el  
SIIA) hasta 31-12-2024  
PROFESOR DE CARRERA TITULAR B TC No Definitivo  
Facultad de Medicina  
Desde 16-05-2024 hasta 31-12-2024

---

---

**Estímulos, programas, premios y reconocimientos**

SNI II 2014 - 2022  
SNI I - 2013

**MARIA ISABEL ALVARADO CABRERO**

**DOCUMENTOS EN REVISTAS**

**Histórico de Documentos**



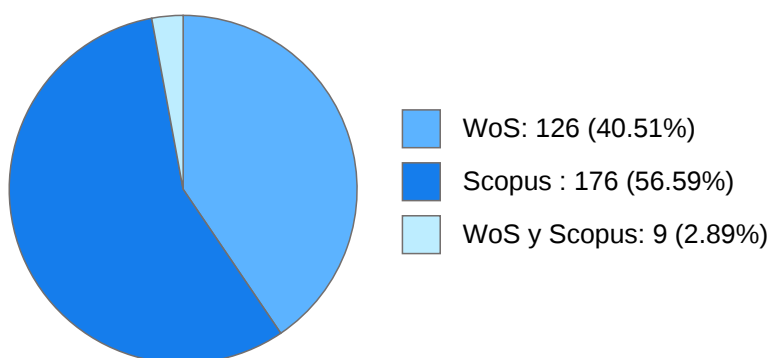

| # | Título                                                                                                                                                | Autores                                                                                                | Revista                                         | Año  |
|---|-------------------------------------------------------------------------------------------------------------------------------------------------------|--------------------------------------------------------------------------------------------------------|-------------------------------------------------|------|
| 1 | Acantholytic squamous cell carcinomas of the cervix: A case series                                                                                    | MARIA ISABEL ALVARADO CABRERO<br>SALIM ABRAHAM BARQUET MUÑOZ<br>DIDIER GIOVANNI PRADA ORTEGA<br>et al. | ANNALS OF<br>DIAGNOSTIC<br>PATHOLOGY            | 2022 |
| 2 | Inflammatory biomarkers and risk of breast cancer among young women in Latin America: a case-control study                                            | MARIA ISABEL ALVARADO CABRERO<br>Fontvieille E. His M. et al.                                          | Bmc Cancer                                      | 2022 |
| 3 | Claudin-18 as a Promising Surrogate Marker for Endocervical Gastric-type Carcinoma                                                                    | MARIA ISABEL ALVARADO CABRERO<br>Kiyokawa T. Hoang L. et al.                                           | AMERICAN<br>JOURNAL OF<br>SURGICAL<br>PATHOLOGY | 2022 |
| 4 | Histologic diversity in chromophobe renal cell carcinoma does not impact survival outcome: A comparative international multi-institutional study      | MARIA ISABEL ALVARADO CABRERO<br>Kolar J. Llauro A.F. et al.                                           | ANNALS OF<br>DIAGNOSTIC<br>PATHOLOGY            | 2022 |
| 5 | Retraction Note to: Cervical adenosquamous carcinoma: detailed analysis of morphology, immunohistochemical profile, and clinical outcomes in 59 cases | MARIA ISABEL ALVARADO CABRERO<br>Stolnicu S. Hoang L. et al.                                           | MODERN<br>PATHOLOGY                             | 2022 |

**MARIA ISABEL ALVARADO CABRERO**

|    |                                                                                                                                                                                                                                                                  |                                                                     |                                        |      |
|----|------------------------------------------------------------------------------------------------------------------------------------------------------------------------------------------------------------------------------------------------------------------|---------------------------------------------------------------------|----------------------------------------|------|
| 6  | The tale of TILs in breast cancer: A report from The International Immuno-Oncology Biomarker Working Group                                                                                                                                                       | MARIA ISABEL ALVARADO CABRERO El Bairi K. Haynes H.R. et al.        | npj Breast Cancer                      | 2021 |
| 7  | The Silva Pattern-based Classification for HPV-associated Invasive Endocervical Adenocarcinoma and the Distinction Between In Situ and Invasive Adenocarcinoma: Relevant Issues and Recommendations From the International Society of Gynecological Pathologists | MARIA ISABEL ALVARADO CABRERO Parra-Herran C. Stolnicu S. et al.    | INT J GYNECOL PATHOL                   | 2021 |
| 8  | Trefoil factor 2 (TFF2) as a surrogate marker for endocervical gastric-type carcinoma                                                                                                                                                                            | MARIA ISABEL ALVARADO CABRERO Takako K. Hoang L. et al.             | INT J GYNECOL PATHOL                   | 2021 |
| 9  | High-grade Neuroendocrine Carcinomas of the Vulva: A Clinicopathologic Study of 16 Cases                                                                                                                                                                         | MARIA ISABEL ALVARADO CABRERO Chen P.P. Ramalingam P. et al.        | AMERICAN JOURNAL OF SURGICAL PATHOLOGY | 2021 |
| 10 | Ovarian mucinous neoplasms, intestinal type, in premenopausal patients, develop in abnormal ovaries                                                                                                                                                              | MARIA ISABEL ALVARADO CABRERO Silva E. Malpica A. et al.            | HUMAN PATHOLOGY                        | 2021 |
| 11 | Anthropometry, body shape in early-life and risk of premenopausal breast cancer among Latin American women: results from the PRECAMA study                                                                                                                       | MARIA ISABEL ALVARADO CABRERO His M. Biessy C. et al.               | SCIENTIFIC REPORTS                     | 2020 |
| 12 | Human epidermal growth factor receptor 2?positive breast cancer is associated with Indigenous American ancestry in Latin American women                                                                                                                          | MARIA ISABEL ALVARADO CABRERO Marker K.M. Zavala V.A. et al.        | CANCER RESEARCH                        | 2020 |
| 13 | How current assay approval policies are leading to unintended imprecision medicine                                                                                                                                                                               | MARIA ISABEL ALVARADO CABRERO Salgado R. Bellizzi A.M. et al.       | LANCET ONCOLOGY                        | 2020 |
| 14 | Preneoplasia of the Breast and Molecular Landscape                                                                                                                                                                                                               | MARIA ISABEL ALVARADO CABRERO Valencia-Cedillo R. Estevez-Castro R. | Archives Of Medical Research           | 2020 |
| 15 | Molecular Oncology of Gynecologic Tumors                                                                                                                                                                                                                         | MARIA ISABEL ALVARADO CABRERO                                       | Archives Of Medical Research           | 2020 |
| 16 | Deciphering the Molecular Pathology of Cancer                                                                                                                                                                                                                    | MARIA ISABEL ALVARADO CABRERO Ferry J.A.                            | Archives Of Medical Research           | 2020 |

**MARIA ISABEL ALVARADO CABRERO**

|    |                                                                                                                                                                                   |                                                                                           |                                                 |      |
|----|-----------------------------------------------------------------------------------------------------------------------------------------------------------------------------------|-------------------------------------------------------------------------------------------|-------------------------------------------------|------|
| 17 | Analysis of Clinical-Pathological Data with Impact on Overall Survival in Male Breast Carcinoma: An International Multi-Institutional Study of 217 Cases                          | MARIA ISABEL ALVARADO CABRERO<br>Boros M. Resetkova E. et al.                             | CHIRURGIA-BUC<br>HAREST                         | 2020 |
| 18 | Human papillomavirus genotypes and P16INK4A expression in squamous penile carcinoma in Mexican patients                                                                           | MARIA ISABEL ALVARADO CABRERO<br>Martínez-Bailón C. Mantilla-Morales A. et al.            | BMC<br>INFECTIOUS<br>DISEASES                   | 2019 |
| 19 | Cervical adenosquamous carcinoma: detailed analysis of morphology, immunohistochemical profile, and clinical outcomes in 59 cases                                                 | MARIA ISABEL ALVARADO CABRERO<br>Stolnicu S. Hoang L. et al.                              | MODERN<br>PATHOLOGY                             | 2019 |
| 20 | Neuroendocrine tumors of the fallopian tube: Report of a case series and review of the literature                                                                                 | MARIA ISABEL ALVARADO CABRERO<br>Grondin K. Lidang M. et al.                              | INT J GYNECOL<br>PATHOL                         | 2019 |
| 21 | Pathologic Prognostic Factors in Endometrial Carcinoma (Other Than Tumor Type and Grade)                                                                                          | MARIA ISABEL ALVARADO CABRERO<br>Singh N. Hirschowitz L. et al.                           | INT J GYNECOL<br>PATHOL                         | 2019 |
| 22 | Endometrial Carcinoma, Grossing and Processing Issues: Recommendations of the International Society of Gynecologic Pathologists                                                   | MARIA ISABEL ALVARADO CABRERO<br>Malpica A. Euscher E.D. et al.                           | INT J GYNECOL<br>PATHOL                         | 2019 |
| 23 | Molecular features of premenopausal breast cancers in Latin American women: Pilot results from the PRECAMA study                                                                  | MARIA ISABEL ALVARADO CABRERO<br>Olivier M. Bouaoun L. et al.                             | PLOS ONE                                        | 2019 |
| 24 | Micropapillary Cervical Adenocarcinoma: A Clinicopathologic Study of 44 Cases                                                                                                     | MARIA ISABEL ALVARADO CABRERO<br>McCluggage W.G. Estevez-Castro R. et al.                 | AMERICAN<br>JOURNAL OF<br>SURGICAL<br>PATHOLOGY | 2019 |
| 25 | Clinical Outcomes of HPV-associated and Unassociated Endocervical Adenocarcinomas Categorized by the International Endocervical Adenocarcinoma Criteria and Classification (IECC) | MARIA ISABEL ALVARADO CABRERO<br>Stolnicu S. Hoang L. et al.                              | AMERICAN<br>JOURNAL OF<br>SURGICAL<br>PATHOLOGY | 2019 |
| 26 | Increased expression of FAK isoforms as potential cancer biomarkers in ovarian cancer                                                                                             | MARIA ISABEL ALVARADO CABRERO<br>LETICIA ROCHA ZAVALA DIEGO<br>JULIO ARENAS ARANDA et al. | ONCOLOGY<br>LETTERS                             | 2019 |
| 27 | Primary renal well-differentiated neuroendocrine tumour (carcinoid): next-generation sequencing study of 11 cases                                                                 | MARIA ISABEL ALVARADO CABRERO<br>Pivovarcikova K. Agaimy A. et al.                        | Histopathology                                  | 2019 |

**MARIA ISABEL ALVARADO CABRERO**

|    |                                                                                                                                                                                                 |                                                                                                     |                                            |      |
|----|-------------------------------------------------------------------------------------------------------------------------------------------------------------------------------------------------|-----------------------------------------------------------------------------------------------------|--------------------------------------------|------|
| 28 | Update of the International Consultation on Urological Diseases on bladder cancer 2018: non-urothelial cancers of the urinary bladder                                                           | MARIA ISABEL ALVARADO CABRERO<br>Alanee S. Murugan P. et al.                                        | WORLD JOURNAL OF UROLOGY                   | 2019 |
| 29 | Data Set for the Reporting of Carcinomas of the Cervix: Recommendations from the International Collaboration on Cancer Reporting (ICCR)                                                         | MARIA ISABEL ALVARADO CABRERO<br>McCluggage W.G. Judge M.J. et al.                                  | INT J GYNECOL PATHOL                       | 2018 |
| 30 | High-Grade renal cell carcinoma with emperipolesis: Clinicopathological, immunohistochemical and Molecular-Genetic analysis of 14 cases                                                         | MARIA ISABEL ALVARADO CABRERO<br>Rotterova P. Martinek P. et al.                                    | HISTOLOGY AND HISTOPATHOLOGY               | 2018 |
| 31 | Noncoding RNA Expression and Targeted Next-Generation Sequencing Distinguish Tubulocystic Renal Cell Carcinoma (TC-RCC) from Other Renal Neoplasms                                              | MARIA ISABEL ALVARADO CABRERO<br>Lawrie C.H. Armesto M. et al.                                      | JOURNAL OF MOLECULAR DIAGNOSTICS           | 2018 |
| 32 | Thymoma: a clinicopathological correlation of 1470 cases                                                                                                                                        | MARIA ISABEL ALVARADO CABRERO<br>Weissferdt A. Kalhor N. et al.                                     | HUMAN PATHOLOGY                            | 2018 |
| 33 | International endocervical adenocarcinoma criteria and classification (IECC): A new pathogenetic classification for invasive adenocarcinomas of the endocervix                                  | MARIA ISABEL ALVARADO CABRERO<br>Stolnicu S. Barsan I. et al.                                       | AMERICAN JOURNAL OF SURGICAL PATHOLOGY     | 2018 |
| 34 | Biomarkers for predicting malignant pleural mesothelioma in a Mexican population                                                                                                                | GUADALUPE AGUILAR MADRID<br>CUAUHTEMOC ARTURO JUAREZ<br>PEREZ MARIA DOLORES OCHOA<br>VAZQUEZ et al. | INT J MED SCI                              | 2018 |
| 35 | Stromal invasion pattern identifies patients at lowest risk of lymph node metastasis in HPV-associated endocervical adenocarcinomas, but is irrelevant in adenocarcinomas unassociated with HPV | MARIA ISABEL ALVARADO CABRERO<br>Stolnicu S. Barsan I. et al.                                       | GYNECOLOGIC ONCOLOGY                       | 2018 |
| 36 | Predominantly cystic clear cell renal cell carcinoma and multilocular cystic renal neoplasm of low malignant potential form a low-grade spectrum                                                | MARIA ISABEL ALVARADO CABRERO<br>Tretiakova M. Mehta V. et al.                                      | VIRCHOWS ARCH                              | 2018 |
| 37 | HPV could be a potential factor of survival in laryngeal cancer: A preliminary study in Mexican patients                                                                                        | MARIA ISABEL ALVARADO CABRERO<br>CRUZ VARGAS DE LEON Peralta R. et al.                              | ASIAN PACIFIC JOURNAL OF CANCER PREVENTION | 2018 |

**MARIA ISABEL ALVARADO CABRERO**

|    |                                                                                                                                                                                                                                                                                                              |                                                                                         |                                                     |      |
|----|--------------------------------------------------------------------------------------------------------------------------------------------------------------------------------------------------------------------------------------------------------------------------------------------------------------|-----------------------------------------------------------------------------------------|-----------------------------------------------------|------|
| 38 | Diagnostic algorithmic proposal based on comprehensive immunohistochemical evaluation of 297 invasive endocervical adenocarcinomas                                                                                                                                                                           | MARIA ISABEL ALVARADO CABRERO<br>Stolnicu S. Barsan I. et al.                           | AMERICAN JOURNAL OF SURGICAL PATHOLOGY              | 2018 |
| 39 | Androgen Receptor (AR) Expression in Invasive Male Breast Carcinoma (MBC): An International Multi-Institutional Review of 168 Cases Emphasizing the Potential Use of AR as a Therapeutic Target                                                                                                              | MARIA ISABEL ALVARADO CABRERO<br>Stolnicu, S. Moncea, D. et al.                         | APPLIED IMMUNOHISTOCHEMISTRY & MOLECULAR MORPHOLOGY | 2017 |
| 40 | Warthin-like papillary renal cell carcinoma: Clinicopathologic, morphologic, immunohistochemical and molecular genetic analysis of 11 cases                                                                                                                                                                  | MARIA ISABEL ALVARADO CABRERO<br>Skenderi, F. Uamec, M. et al.                          | ANNALS OF DIAGNOSTIC PATHOLOGY                      | 2017 |
| 41 | Factors predicting pelvic lymph node metastasis, relapse, and disease outcome in pattern C endocervical adenocarcinomas                                                                                                                                                                                      | MARIA ISABEL ALVARADO CABRERO<br>Roma A.A. Park K.J. et al.                             | INT J GYNECOL PATHOL                                | 2017 |
| 42 | Immunohistochemical assessment of HER2 expression in gastric cancer. A clinicopathologic study of 93 cases                                                                                                                                                                                                   | MARIA ISABEL ALVARADO CABRERO<br>RAFAEL MEDRANO GUZMAN<br>Gil-Hernández S. et al.       | CIRUGIA Y CIRUJANOS                                 | 2017 |
| 43 | Role of Lymphovascular Invasion in Pattern C Invasive Endocervical Adenocarcinoma                                                                                                                                                                                                                            | MARIA ISABEL ALVARADO CABRERO<br>Roma A.A. Park K.J. et al.                             | AMERICAN JOURNAL OF SURGICAL PATHOLOGY              | 2017 |
| 44 | Consenso Mexicano sobre diagnóstico y tratamiento del cancer mamario                                                                                                                                                                                                                                         | MARIA ISABEL ALVARADO CABRERO<br>OSCAR GALINDO VAZQUEZ RODRIGO<br>GUZMAN ALVAREZ et al. | GACETA MEXICANA DE ONCOLOGIA                        | 2017 |
| 45 | HPV Involvement in Head and Neck Cancers: Comprehensive Assessment of Biomarkers in 3680 Patients                                                                                                                                                                                                            | MARIA ISABEL ALVARADO CABRERO<br>Castellsagué, X. Alemany, L. et al.                    | JNCI-JOURNAL OF THE NATIONAL CANCER INSTITUTE       | 2016 |
| 46 | Molecular genetic alterations in renal cell carcinomas with tubulocystic pattern: tubulocystic renal cell carcinoma, tubulocystic renal cell carcinoma with heterogenous component and familial leiomyomatosis-associated renal cell carcinoma. Clinicopathologic and molecular genetic analysis of 15 cases | MARIA ISABEL ALVARADO CABRERO<br>Uamec M. Skenderi F. et al.                            | APPLIED IMMUNOHISTOCHEMISTRY & MOLECULAR MORPHOLOGY | 2016 |
| 47 | Role of Human Papillomavirus in Penile Carcinomas Worldwide                                                                                                                                                                                                                                                  | MARIA ISABEL ALVARADO CABRERO<br>Alemany L. Cubilla A. et al.                           | EUR UROL                                            | 2016 |

**MARIA ISABEL ALVARADO CABRERO**

|    |                                                                                                                                                                             |                                                                                    |                                                     |      |
|----|-----------------------------------------------------------------------------------------------------------------------------------------------------------------------------|------------------------------------------------------------------------------------|-----------------------------------------------------|------|
| 48 | Cystic renal oncocytoma and tubulocystic renal cell carcinoma: Morphologic and immunohistochemical comparative study                                                        | MARIA ISABEL ALVARADO CABRERO<br>Skenderi F. Uamec M. et al.                       | APPLIED IMMUNOHISTOCHEMISTRY & MOLECULAR MORPHOLOGY | 2016 |
| 49 | New pattern-based personalized risk stratification system for endocervical adenocarcinoma with important clinical implications and surgical outcome                         | MARIA ISABEL ALVARADO CABRERO<br>JOSE GREGORIO CHANONA VILCHIS<br>Roma A.A. et al. | GYNECOLOGIC ONCOLOGY                                | 2016 |
| 50 | HER2/neu, p53, MIB1 and PAX8 immunoexpression in Primary Serous Fallopian Tube Carcinomas;                                                                                  | MARIA ISABEL ALVARADO CABRERO<br>Kiyokawa T. Piña P. et al.                        | Revista Espanola de Patologia                       | 2016 |
| 51 | Pattern classification of endocervical adenocarcinoma: Reproducibility and review of criteria                                                                               | MARIA ISABEL ALVARADO CABRERO<br>Rutgers J.K.L. Roma A.A. et al.                   | MODERN PATHOLOGY                                    | 2016 |
| 52 | Vascular invasion in uterine sarcomas and its significance. A multi-institutional study                                                                                     | MARIA ISABEL ALVARADO CABRERO<br>JOSE GREGORIO CHANONA VILCHIS<br>Roma A.A. et al. | HUMAN PATHOLOGY                                     | 2015 |
| 53 | Invasive endocervical adenocarcinoma: A new pattern-based classification system with important clinical significance                                                        | MARIA ISABEL ALVARADO CABRERO<br>JOSE GREGORIO CHANONA VILCHIS<br>Roma A.A. et al. | AMERICAN JOURNAL OF SURGICAL PATHOLOGY              | 2015 |
| 54 | Human papillomavirus DNA prevalence and type distribution in anal carcinomas worldwide                                                                                      | MARIA ISABEL ALVARADO CABRERO<br>Alemany L. Saunier M. et al.                      | INTERNATIONAL JOURNAL OF CANCER                     | 2015 |
| 55 | Update for the practicing pathologist: The International Consultation On Urologic Disease-European association of urology consultation on bladder cancer                    | MARIA ISABEL ALVARADO CABRERO<br>Amin M.B. Smith S.C. et al.                       | MODERN PATHOLOGY                                    | 2015 |
| 56 | Pathological factors, behavior, and histological prognostic risk groups in subtypes of penile squamous cell carcinomas (SCC)                                                | MARIA ISABEL ALVARADO CABRERO<br>Sanchez D.F. Soares F. et al.                     | SEMIN DIAGN PATHOL                                  | 2015 |
| 57 | HPV- and non-HPV-related subtypes of penile squamous cell carcinoma (SCC): Morphological features and differential diagnosis according to the new WHO classification (2015) | MARIA ISABEL ALVARADO CABRERO<br>Sanchez D.F. Cañete S. et al.                     | SEMIN DIAGN PATHOL                                  | 2015 |
| 58 | The prognostic significance of histologic type in early stage cervical cancer - A multi-institutional study                                                                 | MARIA ISABEL ALVARADO CABRERO<br>Winer I. Hassan O. et al.                         | GYNECOLOGIC ONCOLOGY                                | 2015 |

**MARIA ISABEL ALVARADO CABRERO**

|    |                                                                                                                                                          |                                                                                                    |                                                         |      |
|----|----------------------------------------------------------------------------------------------------------------------------------------------------------|----------------------------------------------------------------------------------------------------|---------------------------------------------------------|------|
| 59 | Current concepts in breast cancer [Conceptos actuales en el cáncer mamario]                                                                              | MARIA ISABEL ALVARADO CABRERO                                                                      | CIRUGIA Y CIRUJANOS                                     | 2015 |
| 60 | Percepción de las medidas de seguridad y salud en trabajadores de laboratorios de patología                                                              | MARIA ISABEL ALVARADO CABRERO Valencia-Cedillo, R.                                                 | Revista Médica Del Instituto Mexicano Del Seguro Social | 2015 |
| 61 | Atrofia circundante al adenocarcinoma gástrico tipo intestinal. Rendimiento diagnóstico de Sidney y Olga                                                 | PABLO IVAN RAMIREZ MENDOZA<br>MOISES CASARRUBIAS RAMIREZ<br>MARIA ISABEL ALVARADO CABRERO et al.   | Revista Médica Del Instituto Mexicano Del Seguro Social | 2015 |
| 62 | Cáncer colorrectal metastásico, hacia un tratamiento personalizado                                                                                       | MARIA ISABEL ALVARADO CABRERO<br>FRANCISCO JAVIER OCHOA<br>CARRILLO Astudillo-De La Vega H. et al. | GACETA MEXICANA DE ONCOLOGIA                            | 2014 |
| 63 | Assessment of surgical specimens with carcinoma of the colon [Evaluación de piezas quirúrgicas con carcinoma de colon]                                   | MARIA ISABEL ALVARADO CABRERO<br>Mantilla-Morales A.<br>Mendoza-Morales R.C.                       | GACETA MEXICANA DE ONCOLOGIA                            | 2014 |
| 64 | Large contribution of human papillomavirus in vaginal neoplastic lesions: A worldwide study in 597 samples                                               | MARIA ISABEL ALVARADO CABRERO<br>Alemany L. Saunier M. et al.                                      | EUROPEAN JOURNAL OF CANCER                              | 2014 |
| 65 | Case-case comparison of smoking and alcohol risk associations with Epstein-Barr virus-positive gastric cancer                                            | ROBERTO EDUARDO HERRERA<br>GOEPFERT MARIA ISABEL ALVARADO CABRERO Camargo, M. Constanza et al.     | INTERNATIONAL JOURNAL OF CANCER                         | 2014 |
| 66 | Reproducibility of current classifications of endometrial endometrioid glandular proliferations: Further evidence supporting a simplified classification | MARIA ISABEL ALVARADO CABRERO<br>Ordi, Jaume Bergeron, Christine et al.                            | Histopathology                                          | 2014 |
| 67 | Overexpression of hypoxia-inducible factor 1 alpha impacts FoxP3 levels in mycosis fungoides - Cutaneous T-cell lymphoma: Clinical implications          | AMELIA PENICHE CASTELLANOS<br>MARIA ISABEL ALVARADO CABRERO<br>SARA HUERTA YEPEZ et al.            | INTERNATIONAL JOURNAL OF CANCER                         | 2014 |
| 68 | Clinicopathologic Analysis of Choriocarcinoma as a Pure or Predominant Component of Germ Cell Tumor of the Testis                                        | MARIA ISABEL ALVARADO CABRERO<br>Hernandez-Toriz, Narciso Paner, Gladell P.                        | AMERICAN JOURNAL OF SURGICAL PATHOLOGY                  | 2014 |
| 69 | Review of renal carcinoid tumor with focus on clinical and pathobiological aspects                                                                       | MARIA ISABEL ALVARADO CABRERO<br>Kuroda, Naoto Tanaka, Azusa et al.                                | HISTOLOGY AND HISTOPATHOLOGY                            | 2013 |

**MARIA ISABEL ALVARADO CABRERO**

|    |                                                                                                                                                                                                               |                                                                                            |                                        |      |
|----|---------------------------------------------------------------------------------------------------------------------------------------------------------------------------------------------------------------|--------------------------------------------------------------------------------------------|----------------------------------------|------|
| 70 | Carcinoma of the fallopian tube: Results of a multi-institutional retrospective analysis of 127 patients with evaluation of staging and prognostic factors                                                    | MARIA ISABEL ALVARADO CABRERO Stolnicu, Simona Kiyokawa, Takako et al.                     | ANNALS OF DIAGNOSTIC PATHOLOGY         | 2013 |
| 71 | Chromophobe renal cell carcinoma-chromosomal aberration variability and its relation to Paner grading system: An array CGH and FISH analysis of 37 cases                                                      | MARIA ISABEL ALVARADO CABRERO Sperga, Maris Martinek, Petr et al.                          | VIRCHOWS ARCH                          | 2013 |
| 72 | Worldwide human papillomavirus genotype attribution in over 2000 cases of intraepithelial and invasive lesions of the vulva                                                                                   | MARIA ISABEL ALVARADO CABRERO de Sanjose, Silvia Alemany, Laia et al.                      | EUROPEAN JOURNAL OF CANCER             | 2013 |
| 73 | Invasive Endocervical Adenocarcinoma: Proposal for a New Pattern-based Classification System With Significant Clinical Implications: A Multi-institutional Study                                              | MARIA ISABEL ALVARADO CABRERO JOSE GREGORIO CHANONA VILCHIS De Vivar, Andrea Diaz et al.   | INT J GYNECOL PATHOL                   | 2013 |
| 74 | Is human cytomegalovirus associated with breast cancer progression?                                                                                                                                           | MARIA ISABEL ALVARADO CABRERO Utrera-Barillas, Dolores Valdez-Salazar, Hilda-Alicia et al. | INFECT AGENTS CANCER                   | 2013 |
| 75 | Metastatic Ovarian Tumors A Clinicopathologic Study of 150 Cases                                                                                                                                              | MARIA ISABEL ALVARADO CABRERO Rodriguez-Gomez, Adriana Castelan-Pedraza, Jorge et al.      | ANAL QUANT CYTOPATHO                   | 2013 |
| 76 | Correlation between expression of cellular retinol-binding protein 1 and its methylation status in larynx cancer                                                                                              | MARIA ISABEL ALVARADO CABRERO Peralta, Raul Valdivia, Alejandra et al.                     | JOURNAL OF CLINICAL PATHOLOGY          | 2012 |
| 77 | A distinctive translocation carcinoma of the kidney; "rosette forming," t(6;11), HMB45-positive renal tumor: a histomorphologic, immunohistochemical, ultrastructural, and molecular genetic study of 4 cases | MARIA ISABEL ALVARADO CABRERO Petersson, Fredrik Vanecek, Tomas et al.                     | HUMAN PATHOLOGY                        | 2012 |
| 78 | Basaloid Squamous Cell Carcinoma of the Penis With Papillary Features: A Clinicopathologic Study of 12 Cases                                                                                                  | MARIA ISABEL ALVARADO CABRERO Cubilla, Antonio L. Lloveras, Belen et al.                   | AMERICAN JOURNAL OF SURGICAL PATHOLOGY | 2012 |
| 79 | BIK/NBK gene as potential marker of prognostic and therapeutic target in breast cancer patients                                                                                                               | MARIA ISABEL ALVARADO CABRERO DIEGO JULIO ARENAS ARANDA Lopez-Munoz, Eunice et al.         | CLINICAL & TRANSLATIONAL ONCOLOGY      | 2012 |

**MARIA ISABEL ALVARADO CABRERO**

|    |                                                                                                                                                                                                                                                    |                                                                                       |                                        |      |
|----|----------------------------------------------------------------------------------------------------------------------------------------------------------------------------------------------------------------------------------------------------|---------------------------------------------------------------------------------------|----------------------------------------|------|
| 80 | [Clinicopathologic characteristics of 127 cases of gastroenteropancreatic neuroendocrine tumors (GEP-NETs) studied in an oncology hospital].<br>[Características clínico-patológicas de 127 casos de neoplasias neuroendocrinas del aparato gastr] | MARIA ISABEL ALVARADO CABRERO<br>de Anda-González J.<br>Hernández-Hernández B. et al. | REVISTA DE GASTROENTEROLOGIA DE MEXICO | 2012 |
| 81 | Evaluation of in situ cromogenic hibridation compared with immunohistochemistry in breast cancer patients with overexpresion of Her2-neu<br>[Evaluación de la hibridación in situ cromogénica comparado con inmunoistoquímica en mujeres con c]    | MARIA ISABEL ALVARADO CABRERO<br>Valencia-Cedillo R. De<br>Anda-González J. et al.    | GACETA MEXICANA DE ONCOLOGIA           | 2012 |
| 82 | Fine needle aspiration biopsy compared with core needle biopsy in breast cancer diagnosis [Biopsia por aspiracion con aguja fina comparada con aguja de corte en el diagnóstico de cancer de mama]                                                 | MARIA ISABEL ALVARADO CABRERO<br>Hernández-Cruz B. Zavala-Arenas J.A. et al.          | GACETA MEXICANA DE ONCOLOGIA           | 2012 |
| 83 | Human papillomavirus infection as a risk factor for squamous-cell carcinoma of the head and neck [Infección del virus del papiloma humano como un factor de riesgo para carcinoma de células escamosas de cabeza y cuello]                         | MARIA ISABEL ALVARADO CABRERO<br>Pinã-Sánchez P.                                      | GACETA MEXICANA DE ONCOLOGIA           | 2012 |
| 84 | Differentiated liposarcoma to osteosarcoma. A case report [Liposarcoma desdiferenciado a osteosarcoma. Reporte de un caso]                                                                                                                         | MARIA ISABEL ALVARADO CABRERO<br>Torres-Núñez M.G.<br>Castelán-Pedraza J.A.           | GACETA MEXICANA DE ONCOLOGIA           | 2012 |
| 85 | Dermatofibrosarcoma protuberans. A clinico-pathologic study of 90 cases [Dermatofibrosarcoma protuberans. Análisis clínico- patológico de 90 casos]                                                                                                | MARIA ISABEL ALVARADO CABRERO<br>Vásquez-Ramírez M.<br>Valencia-Cedillo R.            | GACETA MEXICANA DE ONCOLOGIA           | 2012 |
| 86 | Expression of CD44 variants 3, 6 and 9 in urothelial cell carcinoma of the urinary bladder and their association with invasion to muscularis propia [Expresión de CD44 variantes 3, 6 y 9 en carcinoma urotelial de vejiga y su asociación con]    | MARIA ISABEL ALVARADO CABRERO<br>Mantilla-Morales A.<br>Salcedo-Vargas M. et al.      | GACETA MEXICANA DE ONCOLOGIA           | 2012 |
| 87 | Pleomorphic adenoma of the lacrimal gland [Adenoma pleomórfico de glándula lagrimal]                                                                                                                                                               | MARIA ISABEL ALVARADO CABRERO<br>Candanedo-Gonzalez F.<br>Camacho-Rebollar L. et al.  | GACETA MEXICANA DE ONCOLOGIA           | 2012 |

**MARIA ISABEL ALVARADO CABRERO**

|    |                                                                                                                                                                                                      |                                                                                                     |                                                         |      |
|----|------------------------------------------------------------------------------------------------------------------------------------------------------------------------------------------------------|-----------------------------------------------------------------------------------------------------|---------------------------------------------------------|------|
| 88 | Endometrial adenocarcinoma: Current concepts [Adenocarcinoma de endometrio: Conceptos actuales]                                                                                                      | MARIA ISABEL ALVARADO CABRERO                                                                       | GACETA MEXICANA DE ONCOLOGIA                            | 2012 |
| 89 | Redefining the productivity and quality of pathologic diagnosis in an Oncology Hospital [Redefinición de la productividad y la calidad de los diagnósticos del patólogo en un Hospital de Oncología] | MARIA ISABEL ALVARADO CABRERO                                                                       | GACETA MEXICANA DE ONCOLOGIA                            | 2012 |
| 90 | The pathologist as a consultant in patient cancer management [El papel del patólogo como consultor en el manejo de los pacientes con cáncer]                                                         | MARIA ISABEL ALVARADO CABRERO                                                                       | GACETA MEXICANA DE ONCOLOGIA                            | 2012 |
| 91 | [Surgical prognostic factors of gastroenteropancreatic neuroendocrine tumors (GEP NET)]. [Tumor neuroendocrino gastroenteropancreático. Factores pronósticos quirúrgicos.]                           | MARIA ISABEL ALVARADO CABRERO<br>DIANA GONZALEZ RODRIGUEZ<br>Medrano-Guzmán R. et al.               | Revista Médica Del Instituto Mexicano Del Seguro Social | 2012 |
| 92 | Leiomyosarcoma of the kidney: Case report [Leiomiomasarcoma renal. Informe de un caso]                                                                                                               | MARIA ISABEL ALVARADO CABRERO<br>Martínez-Cornelio A.<br>Ramos-Salgado F. et al.                    | CIRUGIA Y CIRUJANOS                                     | 2011 |
| 93 | Mammary adenocarcinoma metastases Colonic: A case report and literature review [Metástasis mamaria de un adenocarcinoma colónico: Informe de un caso y revisión de literatura]                       | MARIA ISABEL ALVARADO CABRERO<br>Vivar A.E.S. Mohs-Alfaro M.                                        | GACETA MEDICA DE MEXICO                                 | 2011 |
| 94 | Resectability of primary gastroenteropancreatic neuroendocrine tumor as a prognostic factor for survival                                                                                             | MARIA ISABEL ALVARADO CABRERO<br>Medrano-Guzmán R. López-García S.C. et al.                         | CIRUGIA Y CIRUJANOS                                     | 2011 |
| 95 | Ovarian Dysgerminoma Associated With Fibrosarcoma: A Case Report                                                                                                                                     | MARIA ISABEL ALVARADO CABRERO<br>Valencia-Cedillo, Raquel<br>Mohs-Alfaro, Monica et al.             | INT J GYNECOL PATHOL                                    | 2011 |
| 96 | Review of juxtaglomerular cell tumor with focus on pathobiological aspect                                                                                                                            | MARIA ISABEL ALVARADO CABRERO<br>Kuroda, Naoto Gotoda, Hiroko et al.                                | DIAGNOSTIC PATHOLOGY                                    | 2011 |
| 97 | Case-Control Study of Pleural Mesothelioma in Workers With Social Security in Mexico                                                                                                                 | CUAUHTEMOC ARTURO JUAREZ<br>PEREZ MARIA ISABEL ALVARADO<br>CABRERO Aguilar-Madrid, Guadalupe et al. | AMERICAN JOURNAL OF INDUSTRIAL MEDICINE                 | 2010 |

**MARIA ISABEL ALVARADO CABRERO**

|     |                                                                                                                                                                                                                      |                                                                                               |                                                                  |      |
|-----|----------------------------------------------------------------------------------------------------------------------------------------------------------------------------------------------------------------------|-----------------------------------------------------------------------------------------------|------------------------------------------------------------------|------|
| 98  | Sporadic hybrid oncocytic/chromophobe tumor of the kidney: a clinicopathologic, histomorphologic, immunohistochemical, ultrastructural, and molecular cytogenetic study of 14 cases                                  | MARIA ISABEL ALVARADO CABRERO<br>Petersson, Fredrik Gatalica, Zoran et al.                    | VIRCHOWS<br>ARCH                                                 | 2010 |
| 99  | Ovarian Malignant Melanoma: A Clinicopathologic Study of 5 Cases                                                                                                                                                     | MARIA ISABEL ALVARADO CABRERO<br>Ueng, Shir-Hwa Pinto, Marguerite M. et al.                   | INTERNATIONAL<br>JOURNAL OF<br>SURGICAL<br>PATHOLOGY             | 2010 |
| 100 | A Novel Tumor Grading Scheme for Chromophobe Renal Cell Carcinoma Prognostic Utility and Comparison With Fuhrman Nuclear Grade                                                                                       | MARIA ISABEL ALVARADO CABRERO<br>Paner, Gladell P. Amin, Mahul B. et al.                      | AMERICAN<br>JOURNAL OF<br>SURGICAL<br>PATHOLOGY                  | 2010 |
| 101 | Amebic monocyte locomotion inhibitory factor peptide ameliorates inflammation in CIA mouse model by downregulation of cell adhesion, inflammation/chemotaxis, and matrix metalloproteinases genes                    | JORGE CARLOS ALCOCER VARELA<br>LUIS MANUEL TERAN JUAREZ MARIA ISABEL ALVARADO CABRERO et al.  | INFLAMMATION<br>RESEARCH                                         | 2010 |
| 102 | Renal carcinoid tumor: An immunohistochemical and molecular genetic study of four cases                                                                                                                              | MARIA ISABEL ALVARADO CABRERO<br>Kuroda, Naoto Sima, Radek et al.                             | ONCOLOGY<br>LETTERS                                              | 2010 |
| 103 | Florid Lobular Intraepithelial Neoplasia with Signet Ring Cells, Central Necrosis and Calcifications: A Clinicopathological and Immunohistochemical Analysis of Ten Cases Associated with Invasive Lobular Carcinoma | MARIA ISABEL ALVARADO CABRERO<br>Picon Coronel, Gabriela Valencia Cedillo, Raquel et al.      | Archives Of<br>Medical<br>Research                               | 2010 |
| 104 | Tercera revisión del Consenso Nacional sobre Diagnóstico y Tratamiento del Cáncer Mamario (Tercera de tres partes)                                                                                                   | MARIA ISABEL ALVARADO CABRERO<br>HERIBERTO MEDINA FRANCO<br>ALEJANDRO MOHAR BETANCOURT et al. | Ginecología Y<br>Obstetricia De<br>México                        | 2010 |
| 105 | Rosai-Dorfman disease in the mammary gland. A case report and literature review [Enfermedad de Rosai-Dorfman en glándula mamaria. Informe de un caso y revisión de la literatura]                                    | MARIA ISABEL ALVARADO CABRERO<br>Picón-Coronel G. Palmerín-Bucio M.E. et al.                  | GACETA<br>MEDICA DE<br>MEXICO                                    | 2010 |
| 106 | A proposal to evaluate the productivity and accuracy in diagnostic studies [Propuesta para evaluar productividad y certeza de los diagnósticos patológicos.]                                                         | MARIA ISABEL ALVARADO CABRERO                                                                 | Revista Médica<br>Del Instituto<br>Mexicano Del<br>Seguro Social | 2009 |

**MARIA ISABEL ALVARADO CABRERO**

|     |                                                                                                                                                                                                                                  |                                                                                               |                                                 |      |
|-----|----------------------------------------------------------------------------------------------------------------------------------------------------------------------------------------------------------------------------------|-----------------------------------------------------------------------------------------------|-------------------------------------------------|------|
| 107 | Androgen-deprivation therapy in the management of prostate neuroendocrine cancer [Bloqueo androgénico total en el manejo del cáncer de próstata neuroendocrino]                                                                  | MARIA ISABEL ALVARADO CABRERO<br>Martínez-Cornelio A.<br>González-Pérez J. et al.             | CIRUGIA Y<br>CIRUJANOS                          | 2009 |
| 108 | Gastrointestinal tract stromal tumors in pediatric population. Two case reports and literature review [Tumores estromales del tracto gastrointestinal en población pediátrica. Informe de dos casos y revisión de la literatura] | MARIA ISABEL ALVARADO CABRERO<br>García-Robles B. Medrano-Guzmán R. et al.                    | CIRUGIA Y<br>CIRUJANOS                          | 2009 |
| 109 | Women aged 29 to odynophagia, dyspnea casual, intermittent hoarseness, coughing up hemoptysis and weight loss                                                                                                                    | MARIA ISABEL ALVARADO CABRERO<br>Valencia-Cedillo R.<br>Gallegos-Hernández J.F. et al.        | GACETA<br>MEDICA DE<br>MEXICO                   | 2009 |
| 110 | Incidence of pathologic complete response in women treated with preoperative chemotherapy for locally advanced breast cancer: correlation of histology, hormone receptor status, Her2/Neu, and gross pathologic findings         | MARIA ISABEL ALVARADO CABRERO<br>Alderete-Vazquez, Georgia<br>Quintal-Ramirez, Marissa et al. | ANNALS OF<br>DIAGNOSTIC<br>PATHOLOGY            | 2009 |
| 111 | Histological heterogeneity of Ewing's sarcoma/PNET: an immunohistochemical analysis of 415 genetically confirmed cases with clinical support                                                                                     | MARIA ISABEL ALVARADO CABRERO<br>Llombart-Bosch, Antonio Machado, Isidro et al.               | VIRCHOWS<br>ARCH                                | 2009 |
| 112 | Renal oncocytoma with and without intravascular extension into the branches of renal vein have the same morphological, immunohistochemical, and genetic features                                                                 | MARIA ISABEL ALVARADO CABRERO<br>Hes, Ondrej Michal, Michal et al.                            | VIRCHOWS<br>ARCH                                | 2008 |
| 113 | Renal oncocytoma with and without intravascular extension into the branches of renal vein have the same morphological, immunohistochemical and genetic features                                                                  | MARIA ISABEL ALVARADO CABRERO<br>Hes, Ondrej Michal, Michal et al.                            | VIRCHOWS<br>ARCH                                | 2008 |
| 114 | Chromophobe Renal Cell Carcinoma: Histomorphologic Characteristics and Evaluation of Conventional Pathologic Prognostic Parameters in 145 Cases                                                                                  | MARIA ISABEL ALVARADO CABRERO<br>Amin, Mahul B. Paner, Gladell P. et al.                      | AMERICAN<br>JOURNAL OF<br>SURGICAL<br>PATHOLOGY | 2008 |
| 115 | Multicystic urothelial carcinoma of the bladder with gland-like lumina and with signet-ring cells. A case report                                                                                                                 | MARIA ISABEL ALVARADO CABRERO<br>Perez-Montiel, Delia Hes, Ondrej                             | DIAGNOSTIC<br>PATHOLOGY                         | 2008 |

**MARIA ISABEL ALVARADO CABRERO**

|     |                                                                                                                                                                               |                                                                                                |                                                                  |      |
|-----|-------------------------------------------------------------------------------------------------------------------------------------------------------------------------------|------------------------------------------------------------------------------------------------|------------------------------------------------------------------|------|
| 116 | Adrenal ganglioneuroblastoma in an adult. A case report [Ganglioneuroblastoma de suprarrenal en un adulto. Informe de caso]                                                   | MARIA ISABEL ALVARADO CABRERO<br>Ixquiac-Pineda G.A. Ortiz-Abundez J. et al.                   | CIRUGIA Y<br>CIRUJANOS                                           | 2008 |
| 117 | A 74-year-old man with rhinorrhea and recurrent epistaxis [Hombre de 74 años de edad con rinorrea y epistaxis recurrentes]                                                    | MARIA ISABEL ALVARADO CABRERO<br>De Anda-González J.<br>Valdez-Duarte G.                       | GACETA<br>MEDICA DE<br>MEXICO                                    | 2008 |
| 118 | Multiple maxillofacial brown tumors as primary hyperparathyroidism manifestation [Múltiples tumores pardos maxilofaciales como manifestación de hiperparatiroidismo primario] | MARIA ISABEL ALVARADO CABRERO<br>Reséndiz-Colosia J.A. Flores-Díaz R. et al.                   | GACETA<br>MEDICA DE<br>MEXICO                                    | 2008 |
| 119 | Associated factors for women's non-compliance for cervical cancer screening [Factores asociados con incumplimiento para tamizaje en cáncer de cérvix.]                        | MARIA ISABEL ALVARADO CABRERO<br>ALEJANDRO MOHAR BETANCOURT<br>Hernández-Hernández D.M. et al. | Revista Médica<br>Del Instituto<br>Mexicano Del<br>Seguro Social | 2007 |
| 120 | Clinicopathologic study of 275 cases of gastrointestinal stromal tumors: the experience at 3 large medical centers in Mexico                                                  | MARIA ISABEL ALVARADO CABRERO<br>Vázquez G. Sierra Santiesteban F.I. et al.                    | ANNALS OF<br>DIAGNOSTIC<br>PATHOLOGY                             | 2007 |
| 121 | Immunophenotypic profile of biomarkers related to anti-apoptotic and neural development pathways in the Ewing's Family of Tumors (EFT) and their therapeutic implications     | MARIA ISABEL ALVARADO CABRERO<br>Navarro S. Giraudo P. et al.                                  | ANTICANCER<br>RESEARCH                                           | 2007 |
| 122 | COX-2 expression in invasive breast cancer: Correlation with prognostic parameters and outcome                                                                                | MARIA ISABEL ALVARADO CABRERO<br>Nassar A. Radhakrishnan A. et al.                             | APPLIED<br>IMMUNOHISTOC<br>HEMISTRY &<br>MOLECULAR<br>MORPHOLOGY | 2007 |
| 123 | Mapeo linfático y biopsia del ganglio centinela en cáncer de pene. Estudio de factibilidad y reporte preliminar.                                                              | MARIA ISABEL ALVARADO CABRERO<br>Hernández-Toris N.<br>Quintero-Becerra J. et al.              | CIRUGIA Y<br>CIRUJANOS                                           | 2007 |
| 124 | Vimentin reactivity in renal oncocytoma: Immunohistochemical study of 234 cases                                                                                               | MARIA ISABEL ALVARADO CABRERO<br>Hes O. Michal M. et al.                                       | ARCH PATHOL<br>LAB MED                                           | 2007 |
| 125 | The autopsy: a useless procedure nowadays? [La autopsia: ha muerto?]                                                                                                          | MARIA ISABEL ALVARADO CABRERO                                                                  | Revista Médica<br>Del Instituto<br>Mexicano Del<br>Seguro Social | 2007 |

**MARIA ISABEL ALVARADO CABRERO**

|     |                                                                                                                                                                                                                       |                                                                                         |                                                         |      |
|-----|-----------------------------------------------------------------------------------------------------------------------------------------------------------------------------------------------------------------------|-----------------------------------------------------------------------------------------|---------------------------------------------------------|------|
| 126 | Ovarian expression of markers associated with proliferation or apoptosis in women with diminished ovarian reserve                                                                                                     | VICTOR SAUL VITAL REYES MARIA ISABEL ALVARADO CABRERO Rodríguez-Burford C. et al.       | FERTILITY AND STERILITY                                 | 2006 |
| 127 | Tumor size as predictor of microinvasion, invasion, and axillary metastasis in ductal carcinoma in situ                                                                                                               | MARIA ISABEL ALVARADO CABRERO Maffuz A. Barroso-Bravo S. et al.                         | J EXP CLIN CANC RES                                     | 2006 |
| 128 | Pleura's solitary fibrous tumor. Clinical pathology analysis of 17 cases [Tumor fibroso solitario de la pleura. Análisis clínico-patológico de 17 casos.]                                                             | MARIA ISABEL ALVARADO CABRERO Hernández S. Kelly G J. et al.                            | Revista Médica Del Instituto Mexicano Del Seguro Social | 2006 |
| 129 | Genetic analysis of high altitude paragangliomas                                                                                                                                                                      | MARIA ISABEL ALVARADO CABRERO Jech M. Albores-Saavedra J. et al.                        | ENDOCR PATHOL                                           | 2006 |
| 130 | A subgroup of HOX Abd-B gene is differentially expressed in cervical cancer                                                                                                                                           | CARLOS GUADALUPE PEREZ PLASENCIA MARIA ISABEL ALVARADO CABRERO López R. et al.          | INTERNATIONAL JOURNAL OF GYNECOLOGICAL CANCER           | 2006 |
| 131 | Lobular intraepithelial neoplasia [lobular carcinoma in situ] with comedo-type necrosis: A clinicopathologic study of 18 cases                                                                                        | MARIA ISABEL ALVARADO CABRERO Fadare O. Dadmanesh F. et al.                             | AMERICAN JOURNAL OF SURGICAL PATHOLOGY                  | 2006 |
| 132 | Analysis of the decrease in mortality due to cervical cancer at the Mexican Institute of Social Security, from 1991 to 2005 [Análisis del descenso de la mortalidad por cáncer cervicouterino en el IMSS, 1991-2005.] | MARIA ISABEL ALVARADO CABRERO Gutiérrez-Trujillo G. Martínez-Montañez O.G. et al.       | Revista Médica Del Instituto Mexicano Del Seguro Social | 2006 |
| 133 | Chromophobe renal cell carcinoma with microcystic and adenomatous arrangement and pigmentation - A diagnostic pitfall. Morphological, immunohistochemical, ultrastructural and molecular genetic report of 20 cases   | MARIA ISABEL ALVARADO CABRERO Hes O. Vanecek T. et al.                                  | VIRCHOWS ARCH                                           | 2005 |
| 134 | The number of sentinel nodes identified as prognostic factor in oral epidermoid cancer                                                                                                                                | MARIA ISABEL ALVARADO CABRERO Gallegos-Hernández J.-F. Hernández-Hernández D.-M. et al. | ORAL ONCOLOGY                                           | 2005 |
| 135 | Ovarian denervation and polycystic ovary [Denervación y poliquistosis ováricas]                                                                                                                                       | MARIA ISABEL ALVARADO CABRERO Ayala Yáñez R. Foyo Niembro E. et al.                     | Ginecología Y Obstetricia De México                     | 2005 |
| 136 | Micropapillary carcinoma of the urothelial tract: A clinicopathologic study of 38 cases                                                                                                                               | MARIA ISABEL ALVARADO CABRERO Sierra-Santiesteban F.I. Mantilla-Morales A. et al.       | ANNALS OF DIAGNOSTIC PATHOLOGY                          | 2005 |

**MARIA ISABEL ALVARADO CABRERO**

|     |                                                                                                                                                               |                                                                                           |                                      |      |
|-----|---------------------------------------------------------------------------------------------------------------------------------------------------------------|-------------------------------------------------------------------------------------------|--------------------------------------|------|
| 137 | CD56 reactivity in small cell carcinoma of the uterine cervix                                                                                                 | MARIA ISABEL ALVARADO CABRERO<br>Albores-Saavedra J. Latif S. et al.                      | INT J GYNECOL<br>PATHOL              | 2005 |
| 138 | Prognostic significance of circumferential margin involvement in rectal adenocarcinoma treated with preoperative chemoradiotherapy and low anterior resection | MARIA ISABEL ALVARADO CABRERO<br>Luna-Pérez P. Bustos-Cholico E. et al.                   | JOURNAL OF<br>SURGICAL<br>ONCOLOGY   | 2005 |
| 139 | A sixteen year-old male with right calf pain and motor difficulty [Varón adolescente con dolor en el muslo derecho y dificultad para la deambulaci3n.]        | MARIA ISABEL ALVARADO CABRERO<br>Uc-Pool F. Torres-Vargas S.                              | GACETA<br>MEDICA DE<br>MEXICO        | 2005 |
| 140 | Mapeo linfático y linfadenectomía del ganglio centinela para evitar la disecci3n axilar en mujeres con c3ncer temprano de mama.                               | MARIA ISABEL ALVARADO CABRERO<br>PABLO ANTONIO PICHARDO ROMERO<br>Barroso-Bravo S. et al. | CIRUGIA Y<br>CIRUJANOS               | 2005 |
| 141 | The role of surgery in primary gastric lymphoma: Results of a controlled clinical trial                                                                       | MARIA ISABEL ALVARADO CABRERO<br>Avil3s A. Nambo M.J. et al.                              | ANN SURG                             | 2004 |
| 142 | Spindle and Cuboidal Renal Cell Carcinoma (Loopom). Description of 13 cases [Vretenobunecný a Kuboid3lní Ren3lní Karcinom (Loopom): Popis 13 Pípadu]          | MARIA ISABEL ALVARADO CABRERO<br>Hes O. Hora M. et al.                                    | Casopis Lekarů<br>Česky              | 2004 |
| 143 | Lack of prognostic factors in follicular lymphoma                                                                                                             | MARIA ISABEL ALVARADO CABRERO<br>Avil3s A. Neri N. et al.                                 | LEUKEMIA &<br>LYMPHOMA               | 2003 |
| 144 | Metastases to the breast                                                                                                                                      | MARIA ISABEL ALVARADO CABRERO<br>Carrera 3lvarez M. Pérez Montiel D. et al.               | EJSO                                 | 2003 |
| 145 | Thread-Like Bridging Strands: A Morphologic Feature Present in all Adenomatoid Tumors                                                                         | MARIA ISABEL ALVARADO CABRERO<br>Hes O. Perez-Montiel D.M. et al.                         | ANNALS OF<br>DIAGNOSTIC<br>PATHOLOGY | 2003 |
| 146 | Forty one-Year-Old Woman with Hypercalcemia and Bone lesions [Mujer de 41 Años de Edad, con Hipercalcemia y lesiones Óseas]                                   | MARIA ISABEL ALVARADO CABRERO<br>Torres-Nuñez G. Posadas-Sibaja A. et al.                 | GACETA<br>MEDICA DE<br>MEXICO        | 2003 |
| 147 | Prognostic significance of retrieved lymph nodes per specimenin resected rectal adenocarcinoma after preoperative chemoradiation therapy                      | MARIA ISABEL ALVARADO CABRERO<br>Luna-Pérez P. Rodríguez-Ramírez S. et al.                | Archives Of<br>Medical<br>Research   | 2003 |

**MARIA ISABEL ALVARADO CABRERO**

|     |                                                                                                                                                                                                                       |                                                                                                    |                                        |      |
|-----|-----------------------------------------------------------------------------------------------------------------------------------------------------------------------------------------------------------------------|----------------------------------------------------------------------------------------------------|----------------------------------------|------|
| 148 | Association between high-risk human papillomavirus DNA load and precursor lesions of cervical cancer in Mexican women                                                                                                 | MIRIAM CECILIA GUIDO JIMENEZ<br>MARIA ISABEL ALVARADO CABRERO<br>ALEJANDRO MOHAR BETANCOURT et al. | GYNECOLOGIC ONCOLOGY                   | 2003 |
| 149 | A 66-year-old female with acute respiratory insufficiency. Uremic syndrome, abdominal pain, and diarrhea [Mujer de 66 años de edad con insuficiencia respiratoria aguda, síndrome urémico, dolor abdominal y diarrea] | MARIA ISABEL ALVARADO CABRERO<br>Medel T. Reyna H. et al.                                          | GACETA MEDICA DE MEXICO                | 2002 |
| 150 | Chromophobe renal cell carcinoma. A pathological study of 36 cases [Carcinoma renal de células cromóforas. Un estudio clínico patológico de 36 casos]                                                                 | MARIA ISABEL ALVARADO CABRERO<br>Atencio-Chan A. Rodríguez C. et al.                               | GACETA MEDICA DE MEXICO                | 2002 |
| 151 | A 66-year-old female with enlarged and firm left axillary lymph node [Mujer de 66 años de edad con ganglio linfático axilar izquierdo grande y firme]                                                                 | MARIA ISABEL ALVARADO CABRERO                                                                      | GACETA MEDICA DE MEXICO                | 2002 |
| 152 | Primary sterility and cervical pregnancy. A case report [Esterilidad primaria y embarazo cervical. A propósito de un caso]                                                                                            | MARIA ISABEL ALVARADO CABRERO<br>Canolez L.M.L. Vital Reyes V.S. et al.                            | Ginecología Y Obstetricia De México    | 2002 |
| 153 | A 70-year-old diabetic, hypertensive woman with dysuria, hematuria, and transvaginal bleeding [Mujer de 70 años, diabética e hipertensa, con disuria, hematuria y sangrado transvaginal]                              | MARIA ISABEL ALVARADO CABRERO<br>Hernández-Cruz B. Fernández-Diez J.                               | GACETA MEDICA DE MEXICO                | 2001 |
| 154 | Prevalence of Barrett's esophagus in patients with colorectal carcinoma [Prevalencia de esófago de Barrett en pacientes con carcinoma colorrectal.]                                                                   | MARIA ISABEL ALVARADO CABRERO<br>Sandoval-Arrieta M.I. Alfaro-Fattel L.G. et al.                   | REVISTA DE GASTROENTEROLOGIA DE MEXICO | 2001 |
| 155 | Sporadic type composite pheochromocytoma with neuroblastoma: Clinicomorphologic, DNA content, and ret gene analysis                                                                                                   | MARIA ISABEL ALVARADO CABRERO<br>Candanedo-González F.A.<br>Gamboa-Domínguez A. et al.             | ENDOCR PATHOL                          | 2001 |

**MARIA ISABEL ALVARADO CABRERO**

|     |                                                                                                                                                                                                                                        |                                                                                        |                                        |      |
|-----|----------------------------------------------------------------------------------------------------------------------------------------------------------------------------------------------------------------------------------------|----------------------------------------------------------------------------------------|----------------------------------------|------|
| 156 | Nephrogenic Adenoma of the urinary bladder: A lesion that can be confused with carcinoma. Report of four cases [Adenoma nefrogénico de la vejiga urinaria. Una lesión que puede ser confundida con carcinoma. Reporte de cuatro casos] | MARIA ISABEL ALVARADO CABRERO<br>Rodríguez-Montes C.E.                                 | GACETA MEDICA DE MEXICO                | 2001 |
| 157 | Plasmocytoma of the larynx [Plasmocitoma de laringe]                                                                                                                                                                                   | MARIA ISABEL ALVARADO CABRERO<br>González-Rodríguez J.L.<br>Cevallos-Barrera E. et al. | GACETA MEDICA DE MEXICO                | 2001 |
| 158 | Leiomyoma of the urethra in a Mexican Woman: A rare neoplasm associated with the expression of estrogen receptors by immunohistochemistry                                                                                              | MARIA ISABEL ALVARADO CABRERO<br>Candanedo-Gonzalez F.<br>Sosa-Romero A.               | Archives Of Medical Research           | 2001 |
| 159 | Specific c-K-ras gene mutations as a tumor-response marker in locally advanced rectal cancer treated with preoperative chemoradiotherapy                                                                                               | MARIA ISABEL ALVARADO CABRERO<br>Luna-Pérez P. Segura J. et al.                        | ANNALS OF SURGICAL ONCOLOGY            | 2000 |
| 160 | Intrarenal schwannoma: A report of four cases including three cellular variants                                                                                                                                                        | MARIA ISABEL ALVARADO CABRERO<br>Folpe A.L. Srigley J.R. et al.                        | MODERN PATHOLOGY                       | 2000 |
| 161 | Neoplastic and malignant lesions involving arising involving or in a radial scar: A clinopathologic analysis of 17 cases                                                                                                               | MARIA ISABEL ALVARADO CABRERO<br>Tavassoli F.A.                                        | BREAST J                               | 2000 |
| 162 | Second lethal events associated with treatment for Hodgkin's disease: A review of 2980 patients treated in a single Mexican institute                                                                                                  | MARIA ISABEL ALVARADO CABRERO<br>Avilés A. Neri N. et al.                              | LEUKEMIA & LYMPHOMA                    | 2000 |
| 163 | Gastric stromal tumor with myxoid degeneration. Report of a case and review of the literature [Tumor estromal gástrico con degeneración mixoide. Reporte de un caso y revisión de la literatura.]                                      | MARIA ISABEL ALVARADO CABRERO<br>Ramírez-Balderrama L.<br>Sierra-Santiesteban F.I.     | REVISTA DE GASTROENTEROLOGIA DE MEXICO | 2000 |
| 164 | Benign epithelial inclusions in pelvic lymph nodes. 2 case reports [Inclusiones epiteliales benignas en ganglios linfáticos pélvicos. Informe de dos casos.]                                                                           | MARIA ISABEL ALVARADO CABRERO<br>Sosa Romero A.                                        | Ginecología Y Obstetricia De México    | 2000 |
| 165 | Carcinoma of the fallopian tube: A clinicopathological study of 105 cases with observations on staging and prognostic factors                                                                                                          | MARIA ISABEL ALVARADO CABRERO<br>Young R.H. Vamvakas E.C. et al.                       | GYNECOLOGIC ONCOLOGY                   | 1999 |

**MARIA ISABEL ALVARADO CABRERO**

|     |                                                                                                                                                                                                                                                   |                                                                        |                                                         |      |
|-----|---------------------------------------------------------------------------------------------------------------------------------------------------------------------------------------------------------------------------------------------------|------------------------------------------------------------------------|---------------------------------------------------------|------|
| 166 | Colorectal sarcoma: Analysis of failure patterns                                                                                                                                                                                                  | MARIA ISABEL ALVARADO CABRERO<br>Luna-Pérez P. Rodríguez D.F. et al.   | JOURNAL OF<br>SURGICAL<br>ONCOLOGY                      | 1998 |
| 167 | p53 protein overexpression and response to induction chemoradiation therapy in patients with locally advanced rectal adenocarcinoma                                                                                                               | MARIA ISABEL ALVARADO CABRERO<br>Luna-Perez P. Arriola E.L. et al.     | ANNALS OF<br>SURGICAL<br>ONCOLOGY                       | 1998 |
| 168 | Tuberculous mediastinal lymphadenitis in HIV negative patients with normal parenchima [Linfadenitis tuberculosa mediastinal del adulto VIH negativo (con parenquima pulmonar normal) en un Area de Alta Prevalencia: Reporte de tres casos con pr | MARIA ISABEL ALVARADO CABRERO<br>Freire A.X. De Freire N. et al.       | Oncología<br>(Guayaquil. En línea)                      | 1997 |
| 169 | Tumors of the fimbriated end of the fallopian tube: A clinicopathologic analysis of 20 cases, including nine carcinomas                                                                                                                           | MARIA ISABEL ALVARADO CABRERO<br>Navani S.S. Young R.H. et al.         | INT J GYNECOL<br>PATHOL                                 | 1997 |
| 170 | Anaplastic variant of spermatocytic seminoma                                                                                                                                                                                                      | MARIA ISABEL ALVARADO CABRERO<br>Albores-Saavedra J. Huffman H. et al. | HUMAN<br>PATHOLOGY                                      | 1996 |
| 171 | Modified clearing technique to identify lymph node metastases in post-irradiated surgical specimens from rectal adenocarcinoma                                                                                                                    | MARIA ISABEL ALVARADO CABRERO<br>Sanchez W. Luna-Perez P. et al.       | Archives Of<br>Medical<br>Research                      | 1996 |
| 172 | Laryngeal paraganglioma [PARAGANGLIOMA LARINGEO]                                                                                                                                                                                                  | MARIA ISABEL ALVARADO CABRERO<br>Rodriguez Cuevas S. Santiago Payan H. | Neoplasia                                               | 1996 |
| 173 | Endometrioid carcinoma of the fallopian tube: A clinicopathologic analysis of 26 cases                                                                                                                                                            | MARIA ISABEL ALVARADO CABRERO<br>Navani S.S. Young R.H. et al.         | GYNECOLOGIC<br>ONCOLOGY                                 | 1996 |
| 174 | Malignant phyllodes tumor with liposarcomatous stroma. Case report [TUMOR FILOIDES MALIGNO CON ESTROMA LIPOSARCOMATOSO. INFORME DE UN CASO]                                                                                                       | MARIA ISABEL ALVARADO CABRERO<br>Santiago Payan H. Reyes Burgoa R.E.   | Revista Del<br>Instituto<br>Nacional De<br>Cancerología | 1995 |
| 175 | Clinicopathologic Association and Prognostic Value of MELF Pattern in Invasive Endocervical Adenocarcinoma (ECA) as Classified by IECC                                                                                                            | MARIA ISABEL ALVARADO CABRERO<br>Segura S.E. Hoang L. et al.           | INT J GYNECOL<br>PATHOL                                 |      |
| 176 | Recommendations for streamlining precision medicine in breast cancer care in Latin America                                                                                                                                                        | MARIA ISABEL ALVARADO CABRERO<br>Doimi F. Ortega V. et al.             | Cancer Reports                                          |      |

**MARIA ISABEL ALVARADO CABRERO**

**LIBROS Y CAPITULOS CON ISBN**

**Obras con registro ISBN**



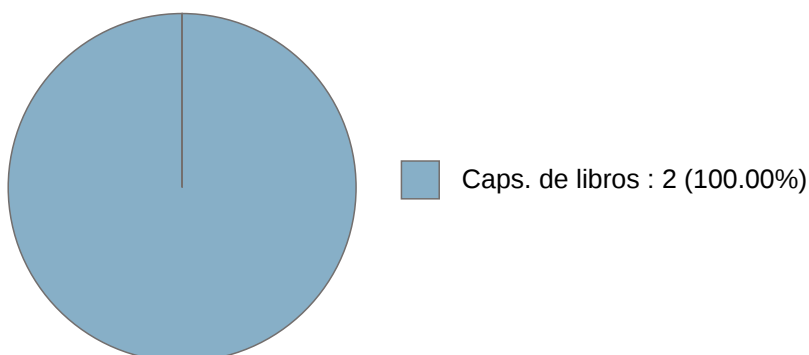

| # | Título                                             | Autores                                                      | Alcance              | Año  | ISBN          |
|---|----------------------------------------------------|--------------------------------------------------------------|----------------------|------|---------------|
| 1 | Gynecological pathology                            | MARIA ISABEL ALVARADO CABRERO Malpica A. Euscher E.D. et al. | Capítulo de un Libro | 2020 | 9783319966816 |
| 2 | Pathology of the Fallopian Tube and Broad Ligament | MARIA ISABEL ALVARADO CABRERO                                | Capítulo de un Libro | 2009 | 9780443069208 |



**Sistema Integral de Información Académica**  
**Coordinación de Planeación, Evaluación y**  
**Simplificación de la Gestión Institucional**  
**Reporte individual**



**MARIA ISABEL ALVARADO CABRERO**

**PARTICIPACIÓN EN PROYECTOS**

**No se encuentran registros en la base de datos de SISEPRO asociados a:**

**MARIA ISABEL ALVARADO CABRERO**

**MARIA ISABEL ALVARADO CABRERO**

**PARTICIPACIÓN EN TESIS**

**Histórico de Colaboraciones en Tesis**

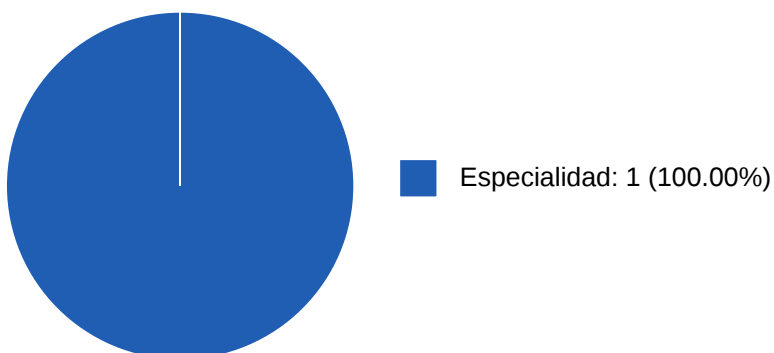

| # | Título del documento                                                     | Tipo de Tesis         | Sinodales                      | Autores                    | Entidad               | Año  |
|---|--------------------------------------------------------------------------|-----------------------|--------------------------------|----------------------------|-----------------------|------|
| 1 | Carcinoma basocelular y sus variantes morfológicas : revisión de 10 años | Tesis de Especialidad | MARIA ISABEL ALVARADO CABRERO, | Herrera López, Omar Josué, | Facultad de Medicina, | 2008 |

**MARIA ISABEL ALVARADO CABRERO**

**DOCENCIA IMPARTIDA**

**Histórico de docencia**



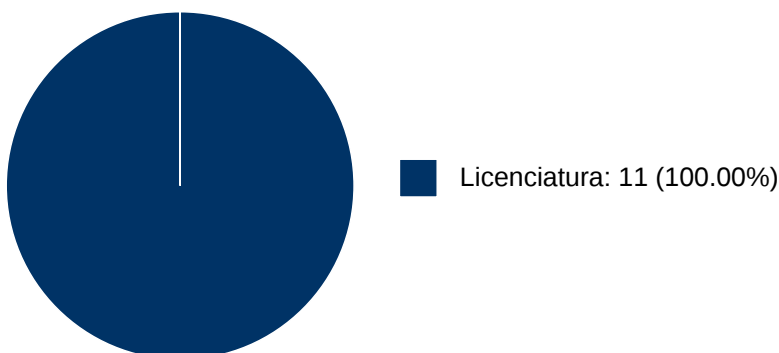

| #  | Nivel titulación | Asignatura            | Entidad              | Alumnos | Semestre |
|----|------------------|-----------------------|----------------------|---------|----------|
| 1  | Licenciatura     | ANATOMIA PATOLOGICA I | Facultad de Medicina | 13      | 2024-1   |
| 2  | Licenciatura     | ANATOMIA PATOLOGICA I | Facultad de Medicina | 13      | 2023-0   |
| 3  | Licenciatura     | ANATOMIA PATOLOGICA I | Facultad de Medicina | 19      | 2020-0   |
| 4  | Licenciatura     | ANATOMIA PATOLOGICA I | Facultad de Medicina | 16      | 2019-0   |
| 5  | Licenciatura     | ANATOMIA PATOLOGICA I | Facultad de Medicina | 19      | 2018-0   |
| 6  | Licenciatura     | ANATOMIA PATOLOGICA I | Facultad de Medicina | 13      | 2017-0   |
| 7  | Licenciatura     | ANATOMIA PATOLOGICA I | Facultad de Medicina | 16      | 2016-0   |
| 8  | Licenciatura     | ANATOMIA PATOLOGICA I | Facultad de Medicina | 14      | 2015-0   |
| 9  | Licenciatura     | ANATOMIA PATOLOGICA I | Facultad de Medicina | 13      | 2014-0   |
| 10 | Licenciatura     | PATOLOGIA             | Facultad de Medicina | 22      | 2009-0   |
| 11 | Licenciatura     | PATOLOGIA             | Facultad de Medicina | 25      | 2008-0   |



**Sistema Integral de Información Académica**  
**Coordinación de Planeación, Evaluación y**  
**Simplificación de la Gestión Institucional**  
**Reporte individual**



**MARIA ISABEL ALVARADO CABRERO**

**PATENTES**

**No se encuentran registros en la base de datos de patentes asociados a:**

**MARIA ISABEL ALVARADO CABRERO**

**MARIA ISABEL ALVARADO CABRERO**

**FUENTES DE INFORMACIÓN**

**Internos**

| # | Información                                                          | Fuente | Sistema     | Periodo   |
|---|----------------------------------------------------------------------|--------|-------------|-----------|
| 1 | Grupos ordinarios y resumen de historias académicas                  | DGAE   | SIAE        | 2008-2025 |
| 2 | Nombramientos, datos generales, estímulos, premios y reconocimientos | DGAPA  | RUPA        | 2008-2025 |
| 3 | Producción Académica                                                 | CH     | Humanindex  | 2008-2021 |
| 4 | Producción Académica                                                 | CIC    | SCIC        | 2000-2017 |
| 5 | Proyectos                                                            | DGPO   | SISEPRO     | 2018-2022 |
| 6 | Tesis                                                                | DGB    | TESIUNAM    | 2008-2025 |
| 7 | Tutorías en Posgrado                                                 | CGEP   | SIIPosgrado | 2008-2021 |

**Externos**

| #  | Información             | Fuente          | Sistema      | Periodo   |
|----|-------------------------|-----------------|--------------|-----------|
| 8  | Documentos Indexados    | Elsevier        | Scopus       | 2008-2025 |
| 9  | Documentos Indexados    | Thomson Reuters | WoS          | 2008-2025 |
| 10 | Obras con registro ISBN | INDAUTOR        | Agencia ISBN | 2008-2025 |
| 11 | Patentes                | IMPI            | SIGA         | 2008-2024 |